Sebaceoma

Pearls



 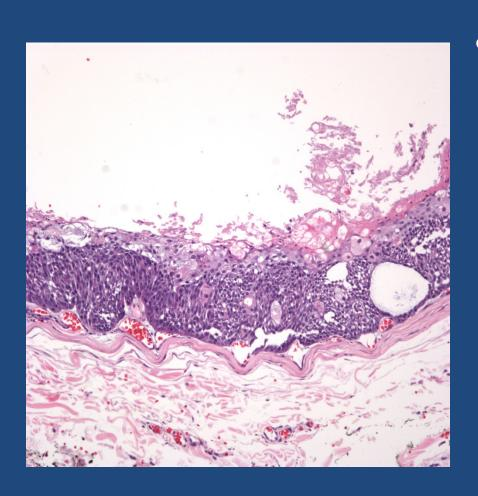 Circumscribed dermal tumor with haphazard proliferation of sebocytes in varying stages of maturation